

Case Report

OBSTETRICS AND GYNECOLOGY RESEARCH

ISSN: 2637-4560

Rare Ovarian Steroid Cell Tumor, Not Otherwise Specified (NOS) With Massive Ascites and Elevated CA125: A Case Report

Yiqun Tang^{1*}, Dandan Chu¹, Yanli Li¹, Bin Cai¹, Shuo Shi^{2*}

Abstract

Ovarian steroid cell tumor, not otherwise specified (SCT-NOS) is an extremely rare ovarian tumor. We reported a unique case with massive ascites and elevated CA125 in a 45-year-old woman who presented with persistent abdominal distention for one month. Preoperative diagnosis was suspected as a malignant ovarian tumor initially due to aggressive signs including markedly elevated CA125 and massive ascites. Therefore, an exploratory laparotomy was performed to prepare for a complete staging surgery once get the pathological evidence of malignancy. However, taking the result of the intraoperative frozen section examination into account, a conservative uniliteral adnexectomy was conducted. Eventually, the pathological diagnosis revealed a benign ovarian steroid cell tumor, not otherwise specified. During the stringent postoperative surveillance, the serum level of testosterone and CA125 decreased to the normal range within one month. At the one-year and two-year follow-up visits, the patient did not have any complaints, and the testosterone serum level remained within the normal range. This rare and unique SCT-NOS case may help gynecologists better understand the clinical behavior of SCT-NOS, and a comprehensive assessment including clinical presentation, radiology, serum testosterone level, and intraoperative frozen section examination may provide guidance in making an operative proposal and choosing the optimal individualized treatment strategies.

Keywords: Ovarian Steroid Cell Tumor; Not Otherwise Specified; Magnetic Resonance Imaging; Massive Ascites; CA125; Testosterone

Introduction

Ovarian steroid cell tumors (SCT) are rare ovarian neoplasms, accounting for less than 0.1% of all ovarian tumors and 5% of ovarian sex-cord stromal tumors [1]. The classification of ovarian SCT was initially proposed by Hayes and Scully in 1987, who divided the type of the tumor into three subtypes based on the cell of origin [2]. Stromal luteomas and Leydig cell tumors arise from ovarian stromal cells and Leydig cells, respectively. The most common subtype is ovarian steroid cell tumor, not otherwise specified (SCT-NOS), which comprises approximately 60% of all ovarian steroid cell tumors. These tumors usually affect unilateral ovaries and have endocrine potentials, with only 25% being nonfunctioning. Therefore, patients often present with virilization due to overexpression of testosterone [2]. Ovarian SCT-NOS typically occurs in premenopausal women with a mean age of 43 years old, and the proportion of malignancy ranges from 25% to 43% [3]. Currently, accurate preoperative diagnosis and management strategy of SCT-NOS can be challenging for clinicians. Benign SCT-NOS behaving in a clinically

Affiliation:

¹Department of Gynecology and Obstetrics, Shanghai Jiaotong University, Shanghai General Hospital, Shanghai, China

²Department of Gynecology, Obstetrics and Gynecology Hospital of Fudan University, No.128 Shenyang Road, Shanghai, China

*Corresponding author:

Yiqun Tang, Department of Gynecology and Obstetrics, Shanghai Jiaotong University, Shanghai General Hospital, Shanghai, China.

Shuo Shi, Department of Gynecology, Obstetrics and Gynecology Hospital of Fudan University, No.128 Shenyang Road, Shanghai, China.

Citation: Yiqun Tang, Dandan Chu, Yanli Li, Bin Cai, Shuo Shi. Rare ovarian steroid cell tumor, not otherwise specified (NOS) with massive ascites and elevated CA125: A case report. Obstetrics and Gynecology Research. 6 (2023): 156-159.

Received: May 05, 2023 Accepted: May 11, 2023 Published: May 17, 2023



malignant manner has rarely been reported so far. Herein, we reported an atypical case of benign SCT-NOS with malignant signs and a good prognosis.

Case Presentation

A 45-year-old Chinese female, premenopausal, gravida 3, para 1, who presented with persistent abdominal distention for one month was admitted to our hospital in December 2018. The patients had a normal menstrual cycle, length, and bleeding, and did not complain of any pain or changes in micturition or bowel movements. She was healthy in general previously and denied any history of taking herbal medication, steroids, supplemental drugs, etc. Physical examination revealed remarkable abdominal distension.

On laboratory analysis, the serum carcinoma antigen 125 (CA125) level was elevated at 355.2 U/ml (normal, < 35 U/ml), and the serum testosterone level also remained high at 358.9 ng/dl (normal, < 100 ng/dl). Other tumor markers were within normal limits as well as serum dehydroepiandrosterone and dehydroepiandrosterone sulfate level.

Sonography reported a large amount of ascites in the abdominal cavity and an endometrial-like ovarian cystic mass measuring 3 - 4 cm was detected on the right adnexal (Figure 1A). Magnetic resonance image (MRI) manifested as a 35 mm well-circumscribed nodule with hyperintensity on Diffusion Weighted Imaging (DWI) along with copious ascites and thickened peritoneum (Figure 1B). Positron emission tomography-computed tomography (PET-CT) showed a solid mass in the right ovary with higher glucose metabolic rate suspicious of malignancy. The peritoneal cytology showed non-malignant ascites. Cervical and endometrial cytology was normal. Gastrointestinal endoscopy and biopsy showed chronic inflammation.

Subsequently, an open surgery was performed to achieve complete resection of the tumor. Nearly two-liter strawcolored ascites were collected. A yellowish solid tumor was identified at the right ovary with no hemorrhage and necrosis on the surface. Frozen section analysis showed the tumor cell is densely packed with vacuolated cytoplasm and some cells resembled signet-ring cells. After careful inspection of abdomen intraoperatively, we performed a unilateral adnexectomy. The final pathologic examination confirmed an ovarian steroid cell tumor, not otherwise specified.

Histological image (Hematoxylin and eosin staining on paraffin-embedded sections) showed cytoplasmic vacuoles that displaced the nuclei simulating a signet-ring cell-like appearance (Figure 2A). Immunohistochemically, the tumor is composed of cells positive for estrogen receptor (ER), progesterone receptor (PR), CD117, CD99, CD56, vimentin, Melan A, OCT3/4 and negative for cytokeratin, Epithelial membrane antigen (EMA), AR, CD10, RCC, CyclinD-1, Syn, Placental alkaline phosphatase(PLAP), PAX-8, β-catenin,

a-inhibin, CgA, WT1 (Table 1). The Ki67 labeling index was less than 1%.

After two days of operation, the patient's serum testosterone level experienced a significant drop from 358.9 ng/dl to 9.6 ng/dl. The serum level of CA125 decreased relatively slowly and reached to normal level 1 month later. In a one-year follow-up and two-year follow-up, the patient has been asymptomatic with normal serum testosterone and without any evidence of recurrences.

Discussion

Ovarian steroid cell tumor, not otherwise specified (SCT-NOS) is an extremely rare ovarian sex cord-stromal tumor with the incidence estimated to be less than 0.1% of all types of ovarian tumors [4]. Due to a variety of steroid hormones, particularly testosterone released by most of these tumors, patients often present with virilization symptoms

Table 1: Immunohistochemistry staining results

Expression	Immunohistochemical markers
Positive	Ki67(1%+), ER, PR, Vimentin, CD117(Part), CD56, CD99, OCT3/4, MelanA
Negative	Pan-cytokeratin, EMA, α-inhibin, AR, CD10, Cyclin D1, RCC, Syn, PLAP, PAX-8, β-catenin, CgA, WT-1

ER = estrogen receptor, PR = progesterone receptor, EMA = epithelial membrane antigen, AR = androgen receptor, RCC

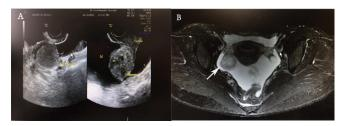

Figure 1: Preoperative pelvic imaging findings. (A) Sonography examination shows a cystic-like mass in the right ovary. (B) The magnetic resonance image displays a mixed cystic and solid mass (indicated by the white arrow) with clear boundaries located in the right adnexal.

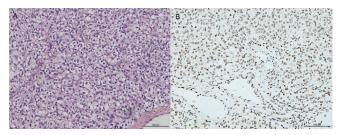

Figure 2: Histological images. (**A**) Hematoxylin and Eosin staining image shows round-like cells which are densely arranged with many vacuoles in the cytoplasm resembling the signet-ring-like cells. (**B**) Immunohistochemistry staining of OCT3/4 shows the cell nuclei were stained and highlighted by OCT3/4 staining. Bar:100um

Citation: Yiqun Tang, Dandan Chu, Yanli Li, Bin Cai, Shuo Shi. Rare ovarian steroid cell tumor, not otherwise specified (NOS) with massive ascites and elevated CA125: A case report. Obstetrics and Gynecology Research. 6 (2023): 156-159.



including hirsutism, temporal baldness, amenorrhea, and so on. Although estrogenic symptoms may also occur, they are less common, affecting only 6%-23% of patients [4]. Massive ascites, on the other hand, are a rare symptom of SCT-NOS. The etiology and pathogenesis remain largely unknown, which contributes to delayed diagnosis and a lack of standard treatment strategies. One study suggested that the dysregulation of the wnt/ β -catenin pathway, indicated by the D32Y mutation in exon 3 of CTNNB1, may be involved in the occurrence and development of this subtype of SCT [5]. Other reported cases have suggested a link between Von Hippel-Lindau syndrome and ovarian steroid cell tumors [5-7]. In the present case, we demonstrate that SCT-NOS with malignant signs preoperatively does not necessarily indicate ovarian cancer. A conservative fertility preservation surgical strategy may be applied in such cases, with careful follow-up surveillance of serum testosterone and CA125.

Accurate diagnosis of SCT-NOS is challenging, and there is no gold standard diagnostic approach, even with the indicator of immunohistochemistry staining. Diagnosis relies on a comprehensive evaluation of symptoms, hormone levels, radiologic findings, histology, and immunohistochemical examinations. Most of these tumors secrete testosterone, leading to virilization symptoms such as hirsutism, acne, amenorrhea, abnormal facial hair growth, and a times alopecia [8-10]. Additionally, estrogen-secreting tumors can cause endometrial hyperplasia and bleeding in postmenopausal women. Rarely, pregestational effects or Cushing's syndrome may occur [10]. In the present case, the patient did not show any symptoms relating to hormone abnormalities but presented with abdominal distention mainly due to a large amount of ascites. The elevated serum level of CA125 and testosterone within a short time, along with imaging findings and massive ascites, led us to suspect a primary ovarian malignant tumor. Unlike previously reported cases, this case was characterized by copious amounts of yellow ascites and an elevated serum level of CA125. Kim et al [11] inferred that the tumor and its ascites mechanically irritated the mesothelium causing overexpression of CA125. During the surgery, a well-circumscribed mass measuring 3 cm in diameter with clear tumor boundaries, no bleeding, and no necrosis was observed in the right ovary. Microscopically, the frozen section showed signet-ring like cell with abundant cytoplasm. After ruling out a gastric signet -like cell tumor and no metastasis was detected in the abdominal cavity, we opted for unilateral adnexectomy and awaited the paraffin sections immunohistochemistry staining results for further treatment decisions.

According to a study, a significant proportion of SCT-NOS, ranging from 25 - 43 % are malignant ovarian tumors [3]. Hayes and Scully analyzed several criteria for predicting the malignancy of these tumors, such as the presence of two or more mitotic figures per 10 high-power fields (92% malignant), exhibiting necrosis (86% malignant) or hemorrhage (77% malignant) and a tumor diameter greater than 7 cm (78% malignant) [2]. However, such criteria do not apply to every single case. It was reported that a Japanese woman diagnosed with ovarian SCT displayed peritoneal dissemination [12]. Although the tumor was morphologically and histologically considered benign on account of Hayes and Scully's criteria, eventually, the clinical diagnosis was malignant and the cytologic result also indicates malignancy. It is important to note that some SCT-NOS can exhibit benign histological features but behave in a malignant way. In our case, the gross and pathological features confirmed a benign ovarian SCT-NOS. The histological staining on paraffin section revealed cytoplasmic vacuoles that displaced the nuclei simulating a signet-ring cell-like appearance.

there Although are no specific diagnostic immunohistochemical markers of SCT-NOS, some of our immunohistochemical outcomes were consistent with the results described in other cases [8]. The Ki67 index was less than 1%, suggesting a degenerative nature rather than a highgrade malignancy. Pan-cytokeratin and EMA staining were negative, ruling out the diagnosis of epithelial carcinoma. Vimentin positive shows the tumor originated from mesothelium tissue. Melan-A is 100% positive in the adrenal gland and related tumors, and could also be found positive in some SCT-NOS cases[13], which probably manifests their derivation from the adrenal gland in SCT-NOS.

Surgery is a common treatment no matter for benign or malignant tumors. An appropriate surgical method requires a customized analysis of the patient's age, demand for preserving fertility, clinical characteristics, histology, and the extent of malignancy of the tumor. To prevent recurrences of malignant tumors, some patients usually received postsurgical adjuvant chemotherapy or radiotherapy, however, the effectiveness has not been verified. For those patients who are not suitable for these therapies, GnRHa may be a good choice to control hyperandrogenism, Zhang reported a patient who had persistent testosterone elevation after surgery, when the patient received GnRHa administration, the testosterone level normalized with no obvious recurrence for 32 months [14]. During the postoperative follow-up, monitoring the hormone level is necessary, and strict long-term follow-up should be adopted in cases with worse prognostic histological features.

In conclusion, SCT-NOS is a rare ovarian tumor and difficult to diagnose preoperatively. The biological behavior of this kind of tumor is not clearly understood. In clinical practice, when confronted with ovarian mass, we should raise awareness of ovarian steroid cell tumors and pay more attention to sex hormone abnormalities and improve the knowledge of clinicopathological features and immunohistochemical markers.

Citation: Yiqun Tang, Dandan Chu, Yanli Li, Bin Cai, Shuo Shi. Rare ovarian steroid cell tumor, not otherwise specified (NOS) with massive ascites and elevated CA125: A case report. Obstetrics and Gynecology Research. 6 (2023): 156-159.



Conflict of Interest Statement

The authors declare no potential conflicts of interest.

Data Availability Statement

Data sharing does not apply to this article as no new data were created or analyzed.

References

- Outwater E K, Wagner B J, Mannion C, McLarney J K, Kim B. Sex cord-stromal and steroid cell tumors of the ovary. RadioGraphics 1998; 18: 1523-1546.
- Hayes M, Scully RE. Ovarian Steroid Cell Tumors (Not Otherwise Specified): A Cli...: The American Journal of Surgical Pathology. Am J Surg Pathol 1987; 11: 835-845.
- 3. Varras M, Vasilakaki T, Skafida E, Akrivis C. Clinical, ultrasonographic, computed tomography and histopathological manifestations of ovarian steroid cell tumour, not otherwise specified: Our experience of a rare case with female virilisation and review of the literature. Gynecological Endocrinology 2011; 27: 412-418.
- 4. Lin M, Bao K, Lu L, Xu S, Liang Y, Cheng X, et al. Ovarian steroid cell tumors, not otherwise specified: analysis of nine cases with a literature review. BMC Endocr Disord 2022; 22.
- 5. Wagner M, Browne H N, Marston Linehan W, Merino M, Babar N, Stratton P. Lipid cell tumors in two women with von Hippel-Lindau syndrome. Obstetrics and Gynecology 2010;116 Suppl 2: 535-539.
- 6. Marques A, Portugal R. Ovarian Steroid Cell Tumor in an Adolescent With Von Hippel-Lindau Syndrome: A Case Report and Review of the Literature. Int J Gynecol Pathol 2020; 39: 473-477.

- Morani A C, Mubarak A I, Bhosale H R, Ramani N S, Waguespack S G, Ying A. Steroid Cell Ovarian Tumor in a Case of von Hippel-Lindau Disease: Demonstrating Lipid Content of the Mass with MR Imaging. Magn Reson Med Sci 2019; 18: 251-252.
- Matsuda S, Yamaguchi Y, Kaseki H, Watanabe K, Ono S, Yamamoto A, et al. Case of ovarian steroid cell tumor diagnosed after presenting acute heart failure. J Obstet Gynaecol Res 2020; 46: 1211-1215.
- Lobaton-Ginsberg M, Malanco-Hernández LM, Ferreira-Hermosillo A. Rare virilizing tumor: ovarian steroid cell tumor, not otherwise specified: a case report. J Med Case Rep 2022; 16.
- 10. Kaelin W G. Molecular basis of the VHL hereditary cancer syndrome. Nat Rev Cancer 2002;2:673-682.
- Kim Y T, Kim S W, Yoon B S, Kim S H, Kim J H, Kim J W, et al. An ovarian steroid cell tumor causing virilization and massive ascites. Yonsei Med J 2007; 48: 142-146.
- 12. Kosaka N, Hasegawa K, Kiuchi K, Ochiai S, Nagai T, Machida H, et al. Cytological Findings of Ascitic Fluid with a Malignant Ovarian Steroid Cell Tumor: A Case Report and Literature Review. Acta Cytol 2017; 61: 165-171. 13. Haroon S, Idrees R, Fatima S, Memon A, Kayani N. Ovarian steroid cell tumor, not otherwise specified: A clinicopathological and immunohistochemical experience of 12 cases. Journal of Obstetrics and Gynaecology Research 2015; 41: 424-431.
- Wang P H, Chao H T, Lee W L. Use of a long-acting gonadotropin-releasing hormone agonist for treatment of steroid cell tumors of the ovary. Fertil Steril 1998; 69: 353-355.